



# CUSTOMFLEX® ARTIFICIALIRIS

*Images and case provided courtesy of Stephen Hamilton, MD, Eye Consultants of Atlanta, PC.*



Patient is a 23 year old female with an airbag injury. She had vitrectomy with retinal detachment repair and lensectomy. Patient had a Gortex sclerally sutured IOL and CUSTOMFLEX® ARTIFICIALIRIS implanted. She is now 20/25 with correction, and has a beautiful color match.



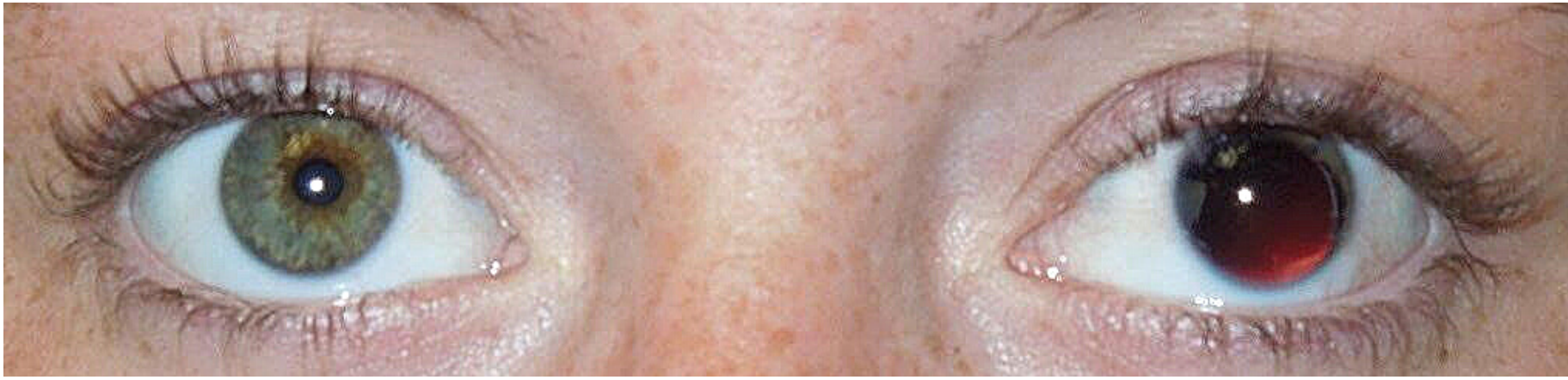

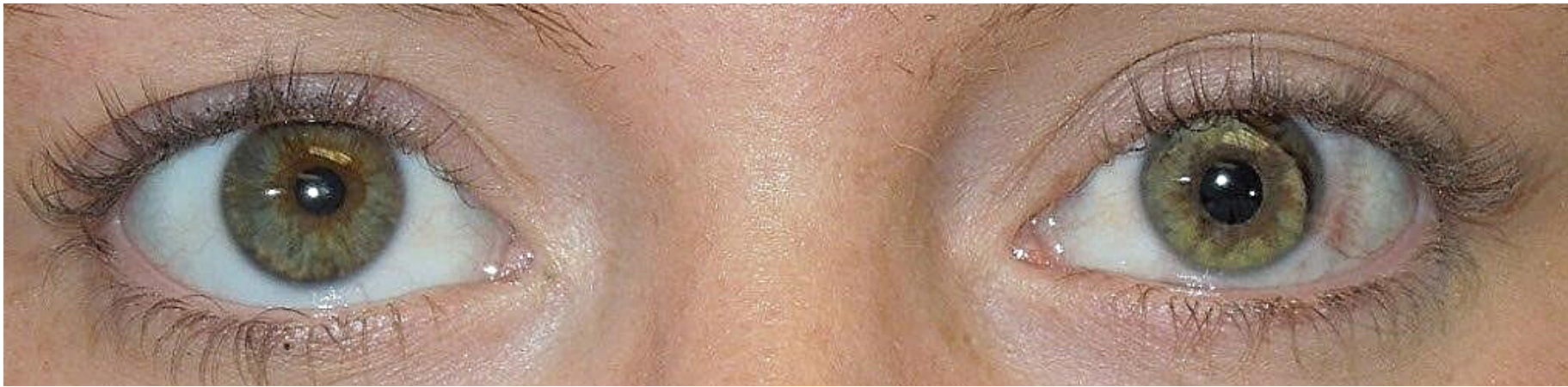

To submit your case, please contact 513-872-1330 or [ggravino@veo-ophthalmics.com](mailto:ggravino@veo-ophthalmics.com):